## Case of ONTD ( Open Neural Tube Defect ) in first trimester





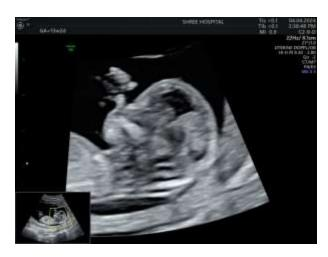

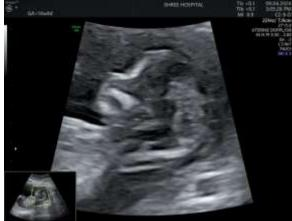

In open spina bifida , there is brainstem thickening and compression of IT and CM



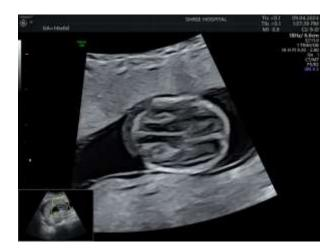

Crash sign



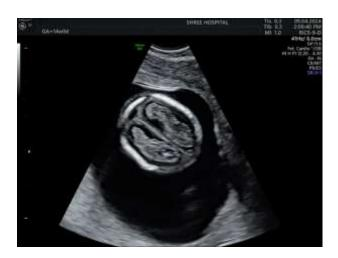

## **Dry ventricles**





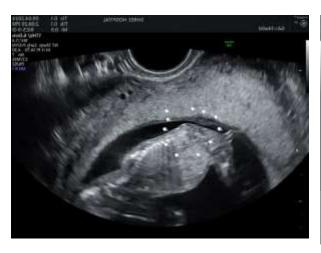

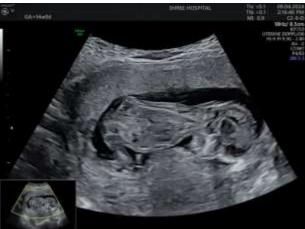

## Direct visualisation of spine



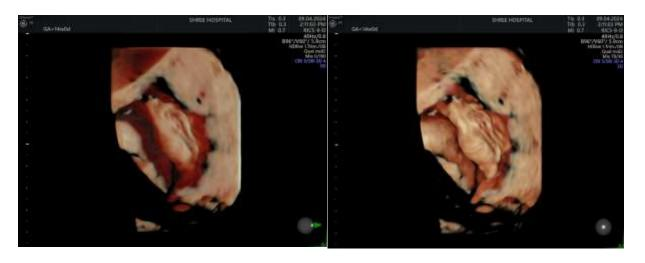

This fetus also had Persistent Right Umbilical Vein



